# OVERVIEW OF THE LYMPHATIC SYSTEM

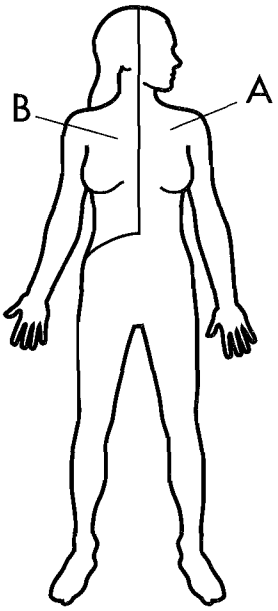


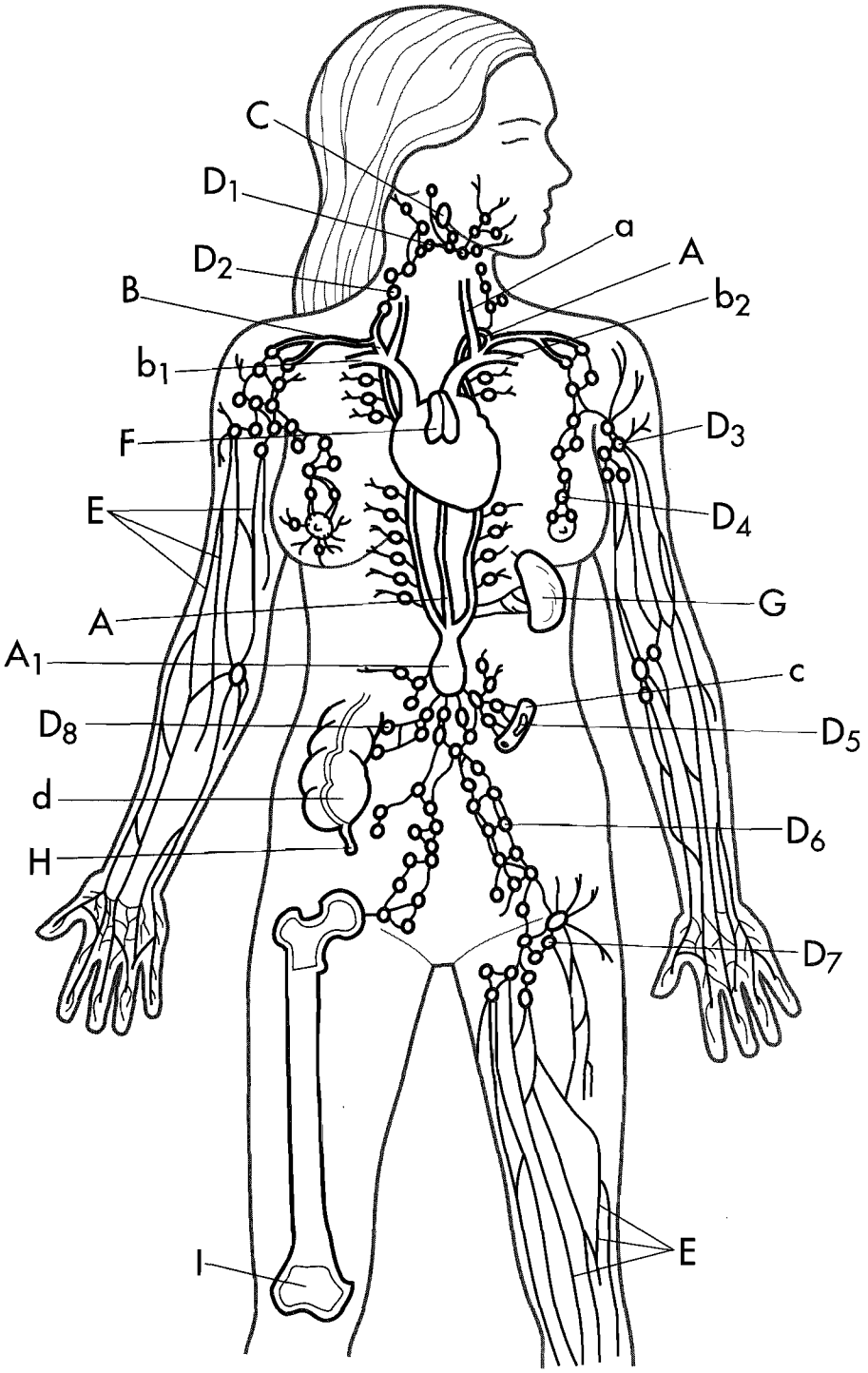


| | | |
|---|---|---|
| Thoracic duct | A | ○ |
| Cisterna chyli | $A_1$ | ○ |
| Right lymphatic duct | B | ○ |
| Palatine tonsil | C | ○ |
| Submandibular lymph nodes | $D_1$ | ○ |
| Cervical lymph nodes | $D_2$ | ○ |
| Axillary lymph nodes | $D_3$ | ○ |
| Mammary lymph nodes | $D_4$ | ○ |
| Peyer's patches | $D_5$ | ○ |
| Iliac lymph nodes | $D_6$ | ○ |
| Inguinal lymph nodes | $D_7$ | ○ |
| Intestinal lymph nodes | $D_8$ | ○ |
| Lymphatic vessels | E | ○ |
| Thymus gland | F | ○ |
| Spleen | G | ○ |
| Appendix | H | ○ |
| Bone marrow | I | ○ |
| Internal jugular vein | a | ○ |
| Right subclavian vein | $b_1$ | ○ |
| Left subclavian vein | $b_2$ | ○ |
| Small intestine | c | ○ |
| Large intestine | d | ○ |