

Grafting of bone defect after extraction of impacted tooth

Case description: Male 27y old. Horizontal #38 tooth impaction. Surgical extraction resulted in deep bone crater and exposed surface of distal root of tooth #37. Augmentation of bone defect and intrabony pocket of distal root #37 (see arrow).

Results: Prevented tooth loss of #37. GRAFTING OF AUTOLOGOUS DENTIN REGENERATES NORMAL BONE ANATOMY AND SUPPORTS TOOTH #37.



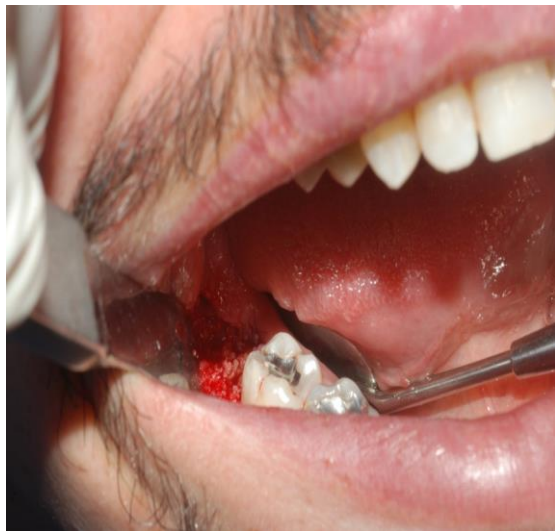

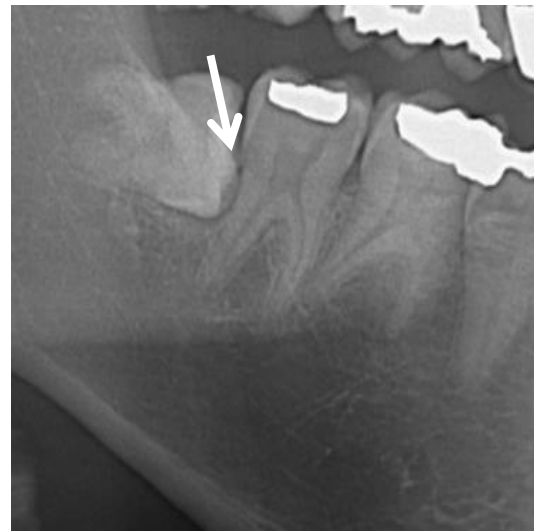

Day of surgery



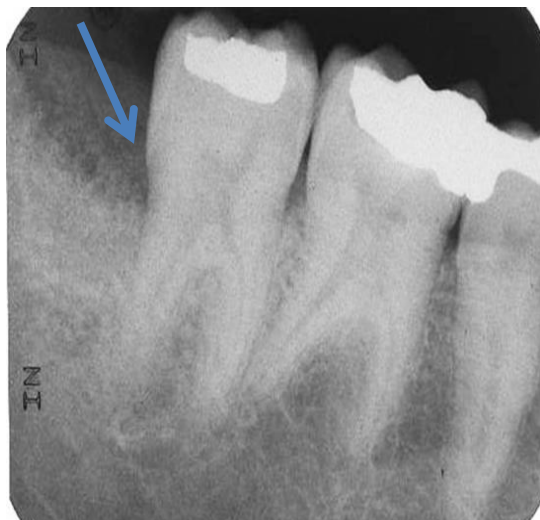

After 3 month



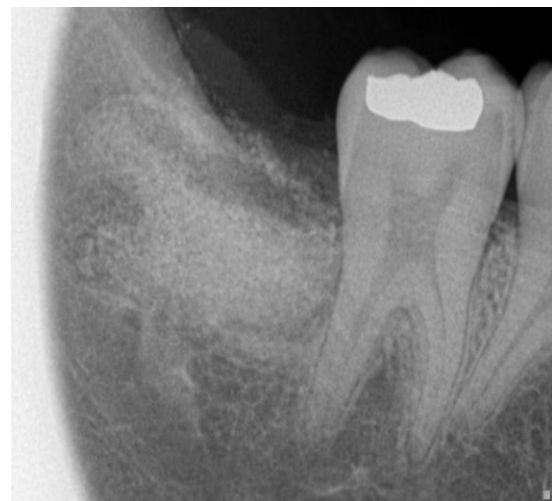

At surgery