

NORMAL KNEE

Healthy

anterior view

Lateral condyle of femur

Fibular collateral ligament

Lateral meniscus

Fibula



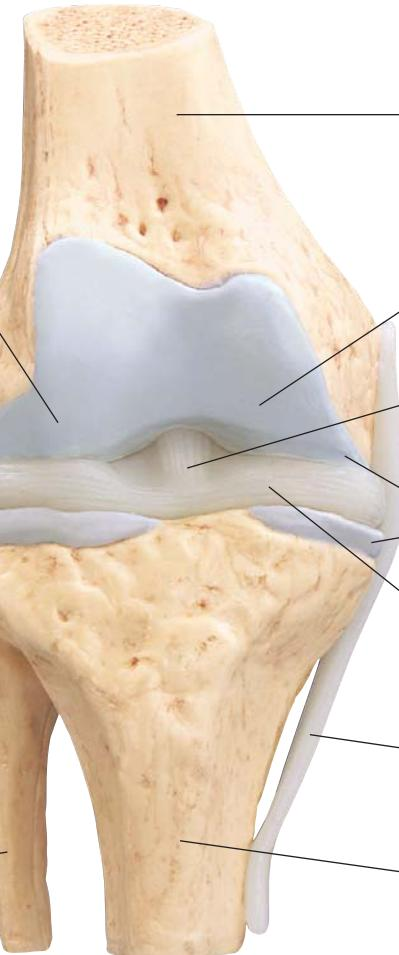

posterior view

Femur

Medial condyle of femur

Anterior cruciate ligament

Articular cartilages

Medial meniscus

Tibial collateral ligament

Tibia





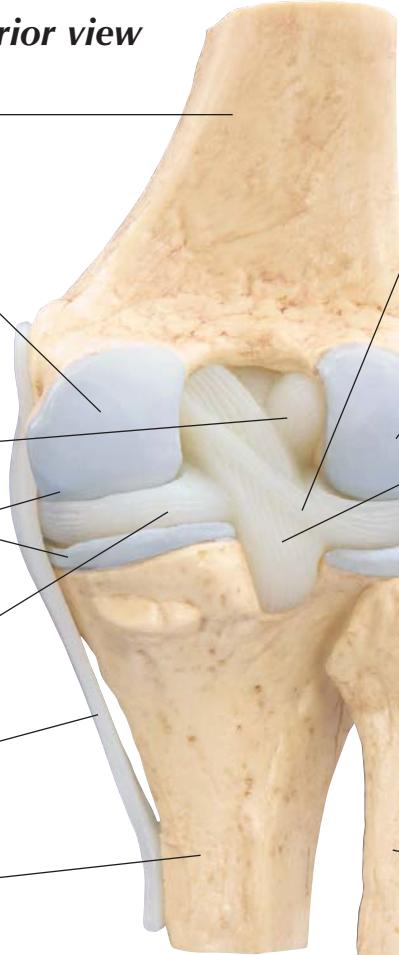

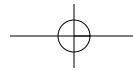

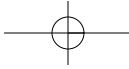

STAGES OF OSTEOARTHRITIS

(Degenerative joint disease)



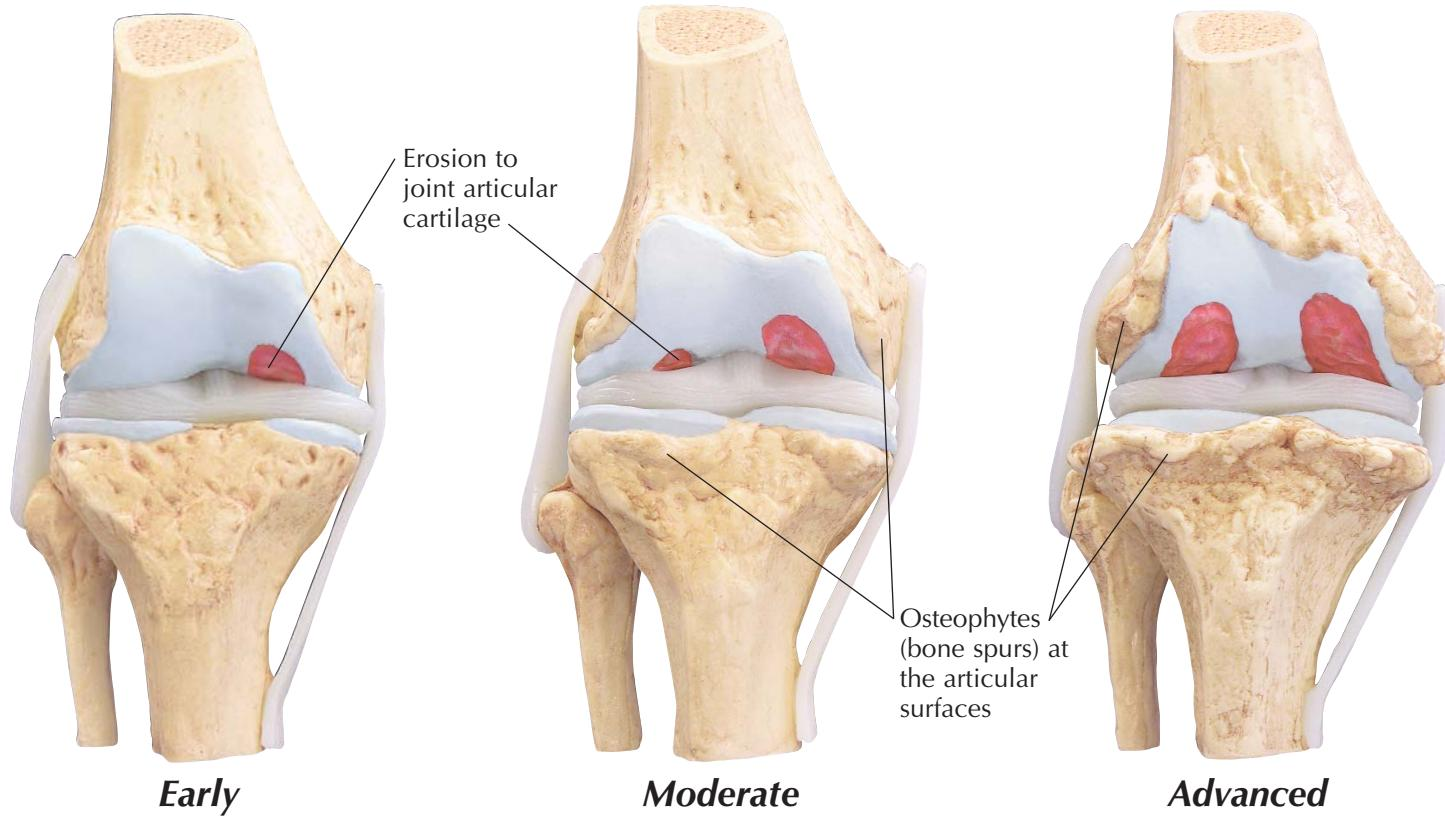

Progression of degenerative joint disease →

