@ArtDeconstructed, LLC



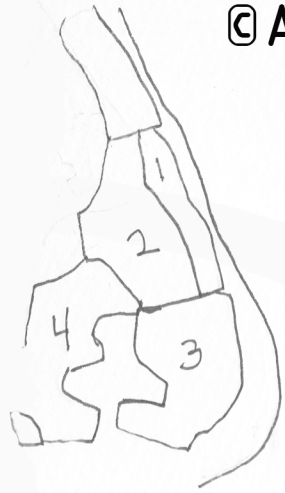

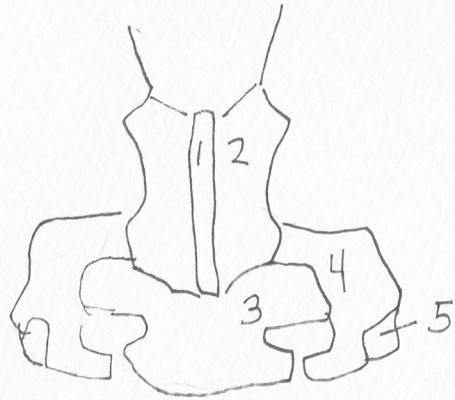

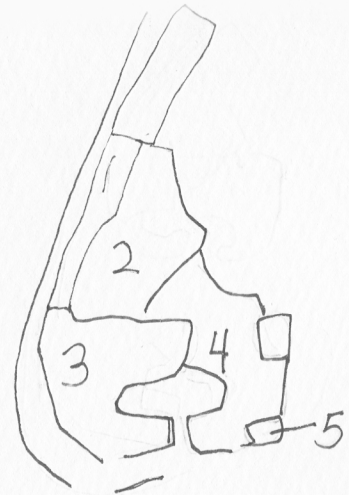

1. Cartilage of Nasal Septum
2. Lateral Nasal Cartilage
3. Greater Alar Cartilage
4. Fibro Fatty Tissue
5. Lesser Alar Cartilage